What is the best diagnosis?

- A. Pigmented seborrheic keratosis
- B. Eccrine Poroma
- C. Irritated seborrheic keratosis
- D. Bowen's disease
- E. Tumor of the follicular infundibulum

Irritated Seborrheic Keratosis

Pearls



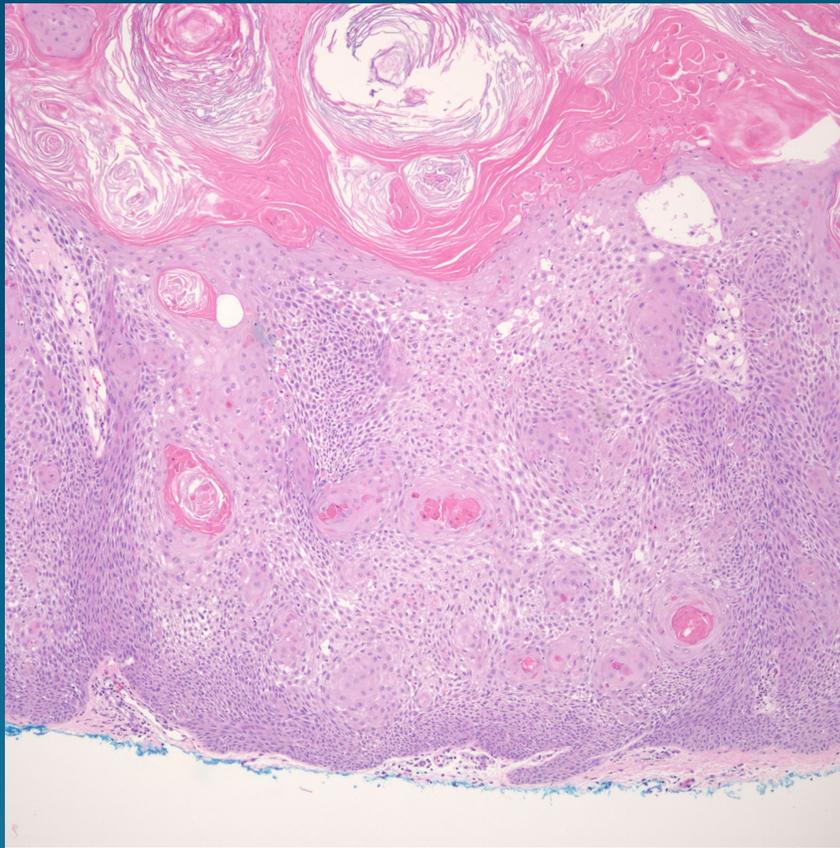

- Typical silhouette of seborrheic keratosis with flattened rete ridge pattern and horn pseudocysts
- Squamous eddies with whorled keratinocytes lacking cytologic atypia